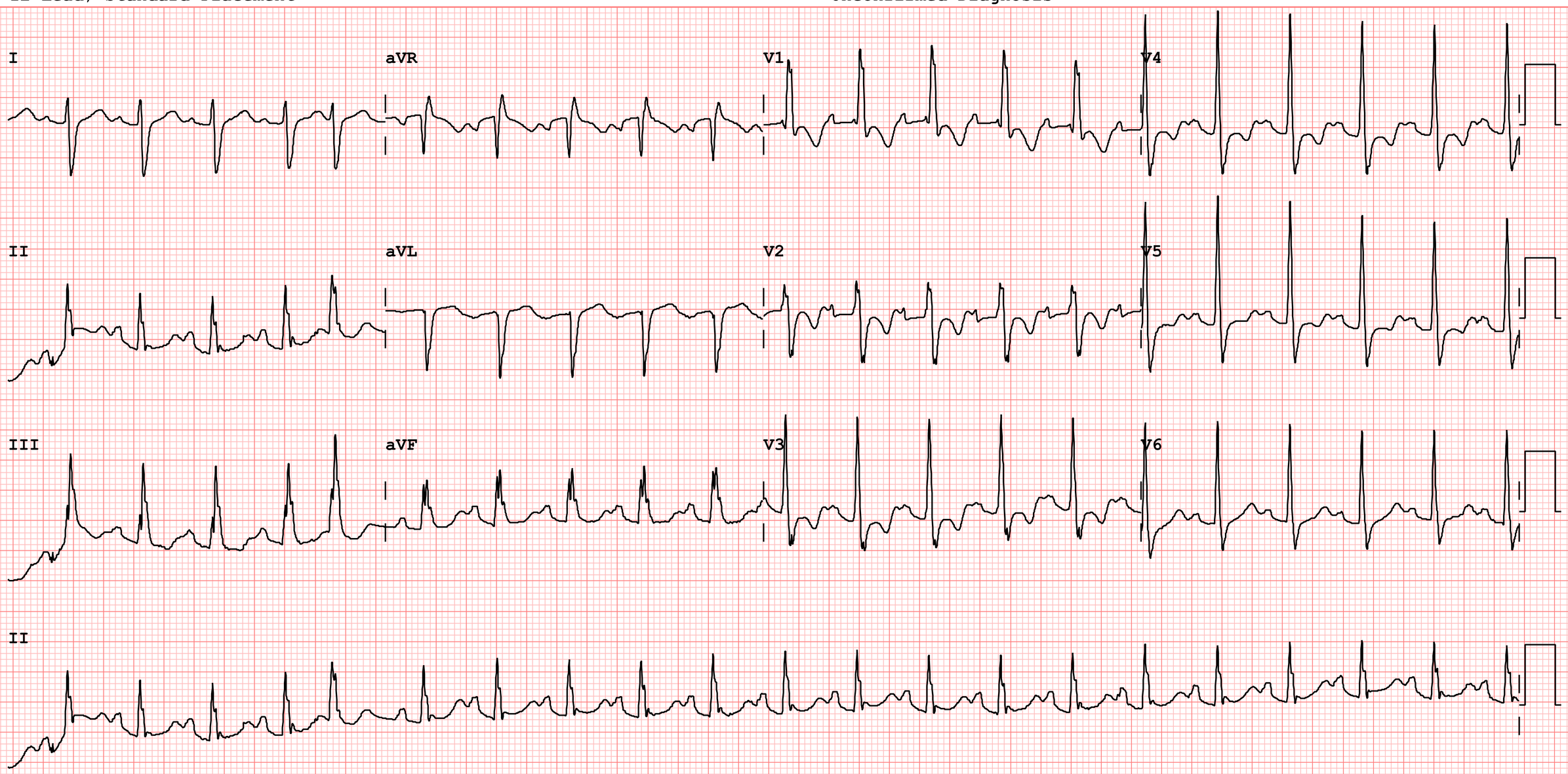
NATHULA SUGUNA 26/02/2021 14:31:14

55 Years Female SRINIVASA HEART CENTRE,HNK,WGL.

Rate	125	. SINUS TACHYCARDIA.....rate> 99
RR	480	. ATRIAL PREMATURE COMPLEX.....SV complex w/ short R-R interval
PR	164	. NONSPECIFIC INTRAVENTRICULAR CONDUCTION DELAY.....QRSd >115mS, not LBBB/RBBB
QRSD	118	. NONSPECIFIC T ABNRM, ANTEROLATERAL LEADS.....T <-0.10mV, I aVL V2-V6
QT	311	. BORDERLINE ST ELEVATION, LATERAL LEADS.....ST >0.06mV, I aVL V5 V6
QTcB	449	. BASELINE WANDER IN LEAD(S) II,III,aVL,aVF,V2
QTcF	397	
--AXIS--		
P	84	
QRS	111	- ABNORMAL ECG -
T	3	

12 Lead; Standard Placement Unconfirmed Diagnosis



Device: Speed: 25 mm/sec Limb: 10 mm/mV Chest: 10.0 mm/mV F 60~ 0.15-150 Hz 100B CL P?